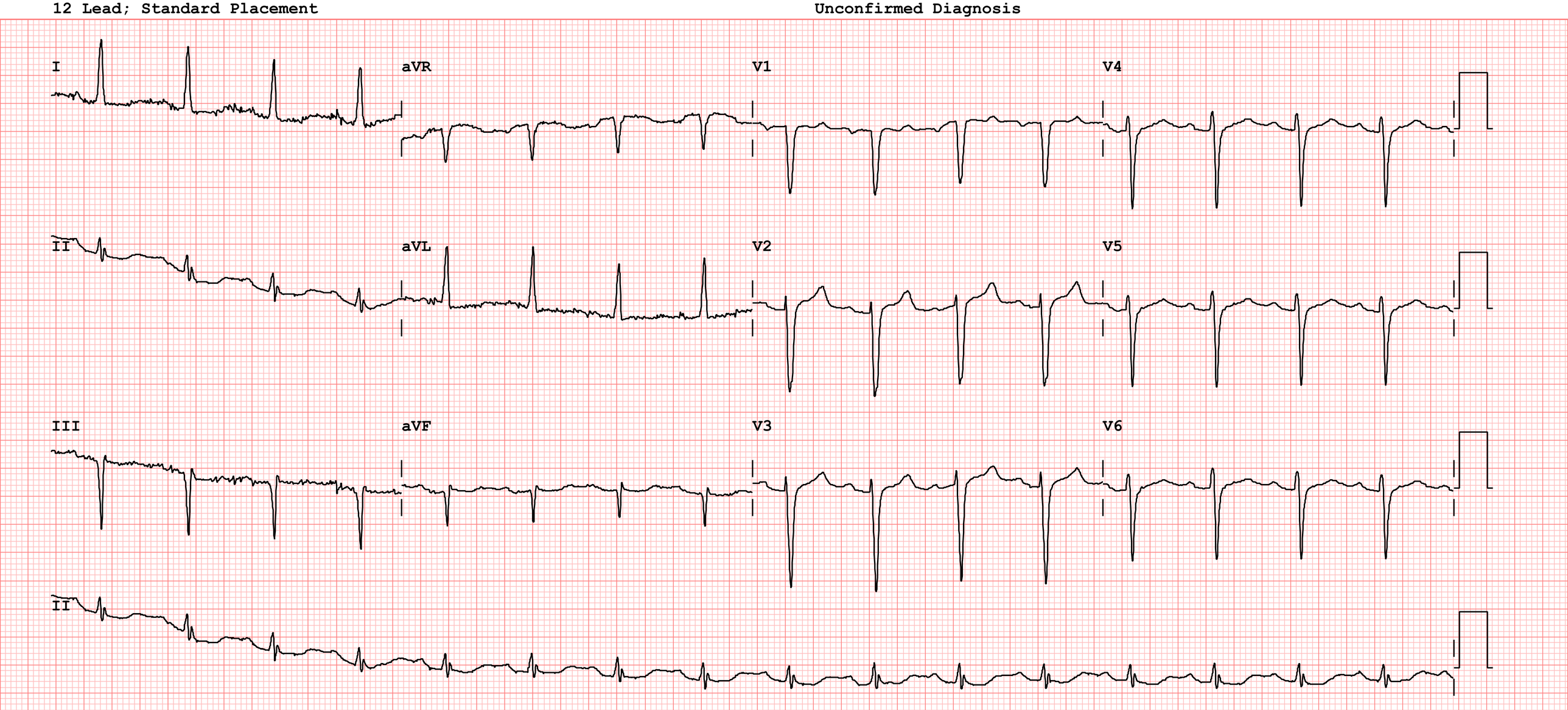
MACHARLLA VENKANNA 08/07/2021 11:35:02

50 Years Male SRINIVASA HEART CENTRE,HNK,WGL.

Rate	98	. SINUS RHYTHM.....normal P axis, V-rate 50- 99
RR	612	. ABNORMAL R-WAVE PROGRESSION, LATE TRANSITION.....QRS area<0 in V5/V6
PR	185	. PROBABLE LEFT VENTRICULAR HYPERTROPHY.....multiple LVH criteria
QRSD	96	. INFERIOR INFARCT, OLD.....Q >35mS, II III aVF
QT	351	. LATERAL LEADS ARE ALSO INVOLVED.....lat Q or ST-T abnormalities
QTcB	449	. BASELINE WANDER IN LEAD(S) I,II,aVR,aVF
QTcF	413	
--AXIS--		
P	41	
QRS	-20	
T	206	

- ABNORMAL ECG -

12 Lead; Standard Placement Unconfirmed Diagnosis



Device: Speed: 25 mm/sec Limb: 10 mm/mV Chest: 10.0 mm/mV F 60~ 0.15-150 Hz 100B CL P?